

## Success rate high for varicocele embolization

July 22 2016

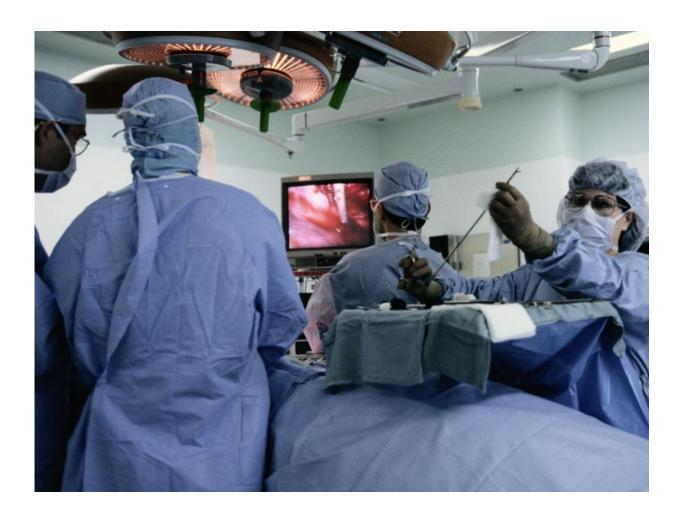

(HealthDay)—Varicocele embolization has a high rate of technical success, with the results being the same regardless of whether the procedure is performed through the neck or groin, according to a study



published online July 11 in the *Journal of Medical Imaging and Radiation Oncology*.

Philipp Riede, from Churchill Hospital in Oxford, U.K., and colleagues identified and analyzed all left-sided varicocele embolizations over a four-year period at their institution with regard to technical success, complications and rates of recurrence. Ninety-five primary left-sided varicocele embolizations were performed by two experienced consultants during the study period.

The researchers found that five cases had a normal initial venogram and five had unsuitable anatomy for embolization. Of the remaining 85 attempted embolizations, 83 were technically successful (98 percent technical success rate). Recurrence was documented in five cases (6 percent recurrence rate) and was associated with more complex local anatomy. These findings were consistent with those international published standards (95 to 100 percent technical success rate; 1.6 to 10 percent recurrence rate). Rates of complications were low, with extravasation reported in 4.7 percent and temporary pain in 3.5 percent. No significant differences were seen in terms of radiation dose/screening time, success, or complications for a groin versus neck approach.

"Varicocele embolization is successful with a low <u>complications</u> rate," the authors write. "Neck and groin access are equally successful with no significant difference in screening time."

**More information:** Abstract

Full Text (subscription or payment may be required)

Copyright © 2016 HealthDay. All rights reserved.



Citation: Success rate high for varicocele embolization (2016, July 22) retrieved 20 April 2024 from <a href="https://medicalxpress.com/news/2016-07-success-high-varicocele-embolization.html">https://medicalxpress.com/news/2016-07-success-high-varicocele-embolization.html</a>

This document is subject to copyright. Apart from any fair dealing for the purpose of private study or research, no part may be reproduced without the written permission. The content is provided for information purposes only.