

The eyes may have it, an early sign of Parkinson's disease

August 16 2018

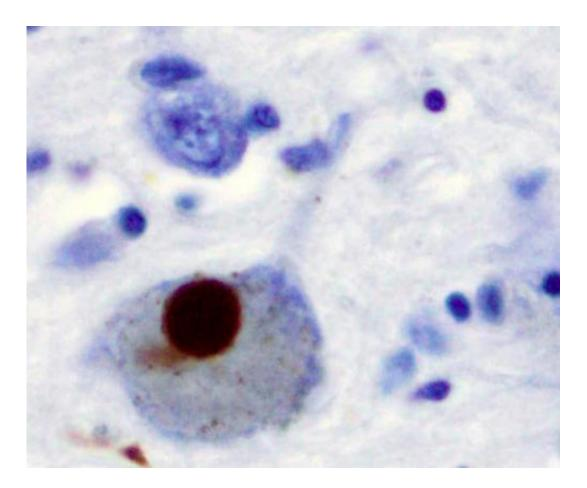

Immunohistochemistry for alpha-synuclein showing positive staining (brown) of an intraneural Lewy-body in the Substantia nigra in Parkinson's disease. Credit: Wikipedia

The eyes may be a window to the brain for people with early Parkinson's



disease. People with the disease gradually lose brain cells that produce dopamine, a substance that helps control movement. Now a new study has found that the thinning of the retina, the lining of nerve cells in the back of the eye, is linked to the loss of such brain cells. The study is published in the August 15, 2018, online issue of *Neurology*, the medical journal of the American Academy of Neurology.

"Our study is the first to show a link between the thinning of the retina and a known sign of the progression of the <u>disease</u>—the loss of <u>brain</u> cells that produce dopamine," said study author Jee-Young Lee, MD, Ph.D., of the Seoul Metropolitan Government—Seoul National University Boramae Medical Center in South Korea. "We also found the thinner the retina, the greater the severity of disease. These discoveries may mean that neurologists may eventually be able to use a simple eye scan to detect Parkinson's disease in its earliest stages, before problems with movement begin."

The study involved 49 people with an average age of 69 who were diagnosed with Parkinson's disease an average of two years earlier but who had not yet started medication. They were compared to 54 people without the disease who were matched for age.

Researchers evaluated each study participant with a complete eye exam as well as high-resolution eye scans that use light waves to take pictures of each layer of the retina. In addition, 28 of the participants with Parkinson's disease also had dopamine transporter positron emission tomography (PET) imaging to measure the density of dopamineproducing cells in the brain.

Researchers found retina thinning, most notably in the two inner layers of the five layers of the retina, in those with Parkinson's disease. For example, for those with Parkinson's disease, the inner most layer of the retina in one section of the eye had an average thickness of 35



micrometers (μ m) compared to an average thickness of 37 μ m for those without the disease.

In addition, the thinning of the retina corresponded with the loss of <u>brain</u> <u>cells</u> that produce dopamine. It also corresponded with the severity of disease. When disability from the disease is measured on a scale of one to five, the people with the most thinning of the retina, or thickness of less than 30 μ m, had average scores of slightly over two, while people with the least thinning, or thickness of about 47 μ m, had average scores of about 1.5.

"Larger studies are needed to confirm our findings and to determine just why retina thinning and the loss of dopamine-producing cells are linked," said Lee. "If confirmed, retina scans may not only allow earlier treatment of Parkinson's disease but more precise monitoring of treatments that could slow progression of the disease as well."

A limitation of the study was that the retina scans focused only on a limited area of the <u>retina</u>. The study was also a snapshot in time and did not follow participants over a long period of time.

Provided by American Academy of Neurology

Citation: The eyes may have it, an early sign of Parkinson's disease (2018, August 16) retrieved 24 April 2024 from <u>https://medicalxpress.com/news/2018-08-eyes-early-parkinson-disease.html</u>

This document is subject to copyright. Apart from any fair dealing for the purpose of private study or research, no part may be reproduced without the written permission. The content is provided for information purposes only.