Combined optical and molecular imaging could guide breast-conserving surgery

1 June 2017



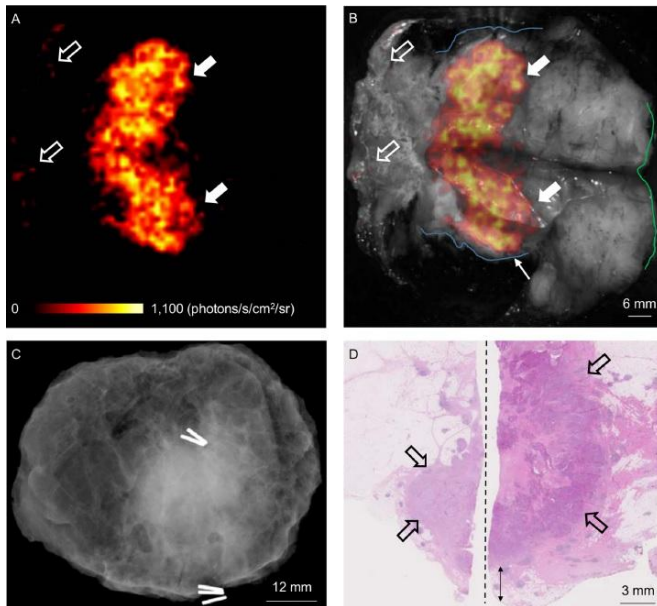

(A) Cerenkov image; (B) Grey-scale photographic image overlaid with Cerenkov signal. An increased signal from the tumor is visible (white arrows); mean radiance is 871 ± 131 photons/s/cm²/sr, mean TBR is 3.22. Both surgeons measured the posterior margin (outlined in blue) as 2 mm (small arrow); a cavity shaving would have been performed if the image had been available intraoperatively. The medial margin (outlined in green) measured >5 mm by both surgeons. Pathology ink prevented assessing the lateral margin; a phosphorescent signal is visible (open arrows). (C) Specimen radiography image. The absence of one surgical clip to mark the anterior margin, and the odd position of the superior margin clip (white arrow) prevented reliable margin assessment. (D) Combined histopathology image from two adjacent pathology slides on which the posterior margin (bottom of image) and part of the primary tumor are visible (open arrows). The distance from the posterior margin measured 3 mm microscopically (double arrow). The medial margin is > 5 mm (not present in image). Credit: A. D. Purushotham, MD, King's College London, UK

Breast-conserving surgery (BCS) is the primary

treatment for early-stage breast cancer, but more accurate techniques are needed to assess resection margins during surgery to avoid the need for follow-up surgeries. Now, in a first-in-human study, British researchers have provided a possible solution using Cerenkov luminescence imaging (CLI), which combines optical and molecular imaging by detecting light emitted by the PET radiotracer F-18-fluorodeoxyglucose (F-18-FDG). CLI's high-resolution and small-sized imaging equipment make it a promising technology for assessing tumor margins during breast tumor surgery. The study is covered in the featured article of *The Journal of Nuclear Medicine's* June 2017 issue.

"Currently, approximately 1 in 5 women who undergo breast-conserving [surgery](#), also known as lumpectomy, require repeat surgery due to inadequate excision of the tumor during the initial surgical procedure," explains Arnie D. Purushotham, MD, professor at King's College London, UK. "By accurately assessing tumor resection margins intraoperatively with CLI, surgeons may be able to completely clear the cancer with a single operation, thereby reducing the number of [breast cancer patients](#) requiring a second, or even third, surgical procedure. Ultimately this could lead to improved patient care and reduced healthcare costs if confirmed in larger clinical studies."

This study included 22 patients with invasive breast cancer. F-18-FDG was injected 45-60 minutes before surgery. Immediately after the excision of tumors, specimens were imaged intraoperatively in an investigational CLI imaging system. The first 10 patients were used to optimize the imaging protocol; the remaining 12 were included in the analysis dataset. Ten of the 12 patients had an elevated tumor radiance on CLI, and agreement among raters on margin distance was good. Sentinel lymph nodes, which used technetium-99m to facilitate identification, were successfully

detected and biopsied in all patients.

F-18-FDG CLI is, therefore, a promising, low-risk technique for intraoperative assessment of tumor margins in breast-conserving surgery. A randomized controlled trial will evaluate the impact of this technique on re-excision rates.

Purushotham points out, "The feasibility of intraoperative CLI as shown in this study, in combination with the wide applicability of F-18-FDG across a range of solid cancers, provides a stepping stone for clinical evaluation of this technology in other solid cancer types that also experience incomplete [tumor](#) resection due to close or involved margins." He also notes, "CLI offers the ability to image clinically approved and widely used PET tracers intraoperatively by using small-sized imaging equipment, thus expanding the field of traditional nuclear medicine."

More information: Maarten R. Grootendorst et al, Intraoperative Assessment of Tumor Resection Margins in Breast-Conserving Surgery Using F-18-FDG Cerenkov Luminescence Imaging: A First-in-Human Feasibility Study, *Journal of Nuclear Medicine* (2017). [DOI: 10.2967/jnumed.116.181032](https://doi.org/10.2967/jnumed.116.181032)

Provided by Society of Nuclear Medicine

APA citation: Combined optical and molecular imaging could guide breast-conserving surgery (2017, June 1) retrieved 15 May 2021 from <https://medicalxpress.com/news/2017-06-combined-optical-molecular-imaging-breast-conserving.html>

This document is subject to copyright. Apart from any fair dealing for the purpose of private study or research, no part may be reproduced without the written permission. The content is provided for information purposes only.