

Alzheimer's one day may be predicted during eye exam

23 August 2018



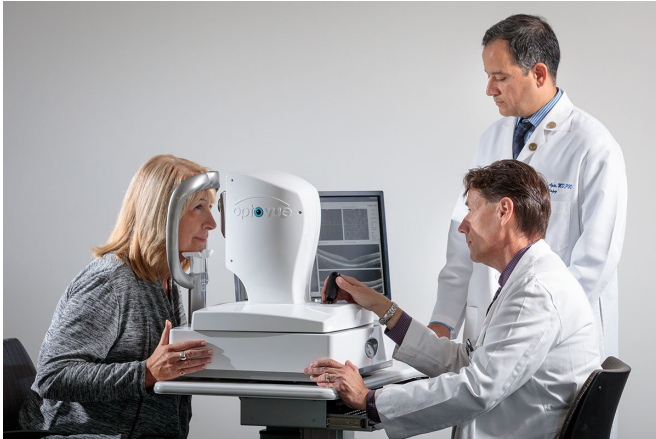

Greg Van Stavern, MD, (seated) and Rajendra Apte, MD, PhD, examine Kathleen Eisterhold's eyes, using technology that one day may make it possible to screen patients for Alzheimer's disease during an eye exam. In a small study, the eye test was able to detect the presence of Alzheimer's damage in older patients with no symptoms of the disease. Credit: Matt Miller

It may be possible in the future to screen patients for Alzheimer's disease using an eye exam.

Using technology similar to what is found in many eye doctors' offices, researchers at Washington University School of Medicine in St. Louis have detected evidence suggesting Alzheimer's in older patients who had no symptoms of the disease.

Their study, involving 30 patients, is published Aug. 23 in the journal *JAMA Ophthalmology*.

"This technique has great potential to become a screening tool that helps decide who should undergo more expensive and invasive testing for Alzheimer's disease prior to the appearance of clinical symptoms," said the study's first author, Bliss E. O'Bryhim, MD, Ph.D., a resident physician in the Department of Ophthalmology & Visual

Sciences. "Our hope is to use this technique to understand who is accumulating abnormal proteins in the brain that may lead them to develop Alzheimer's."

Significant brain damage from Alzheimer's disease can occur years before any symptoms such as memory loss and cognitive decline appear. Scientists estimate that Alzheimer's-related plaques can build up in the brain two decades before the onset of symptoms, so researchers have been looking for ways to detect the disease sooner.

Physicians now use PET scans and lumbar punctures to help diagnose Alzheimer's, but they are expensive and invasive.

In previous studies, researchers examining the eyes of people who had died from Alzheimer's have reported that the eyes of such patients showed signs of thinning in the center of the retina and degradation of the optic nerve.

In the new study, the researchers used a noninvasive technique—called optical coherence tomography angiography—to examine the retinas in eyes of 30 study participants with an average age in the mid 70s, none of whom exhibited clinical symptoms of Alzheimer's.

Those participants were patients in The Memory and Aging Project at Washington University's Knight Alzheimer's Disease Research Center. About half of those in the study had elevated levels of the Alzheimer's proteins amyloid or tau as revealed by PET scans or [cerebrospinal fluid](#), suggesting that although they didn't have symptoms, they likely would develop Alzheimer's. In the other subjects, PET scans and cerebrospinal fluid analyses were normal.

"In the patients with elevated levels of amyloid or tau, we detected significant thinning in the center of the retina," said co-principal investigator Rajendra

S. Apte, MD, Ph.D., the Paul A. Cibis Distinguished Professor of Ophthalmology and Visual Sciences. "All of us have a small area devoid of blood vessels in the center of our retinas that is responsible for our most precise vision. We found that this zone lacking blood vessels was significantly enlarged in people with preclinical Alzheimer's disease."

The eye test used in the study shines light into the eye, allowing a doctor to measure retinal thickness, as well as the thickness of fibers in the optic nerve. A form of that test often is available in ophthalmologist's offices.

For this study, however, the researchers added a new component to the more common test: angiography, which allows doctors to distinguish red blood cells from other tissue in the retina.

"The angiography component allows us to look at blood-flow patterns," said the other co-principal investigator, Gregory P. Van Stavern, MD, a professor of ophthalmology and visual sciences. "In the patients whose PET scans and cerebrospinal fluid showed preclinical Alzheimer's, the area at the center of the retina without blood vessels was significantly larger, suggesting less blood flow."

Added Apte: "The retina and central nervous system are so interconnected that changes in the brain could be reflected in cells in the [retina](#)."

Of the patients studied, 17 had abnormal PET scans and/or lumbar punctures, and all of them also had retinal thinning and significant areas without [blood vessels](#) in the centers of their retinas. The retinas appeared normal in the patients whose PET scans and lumbar punctures were within the typical range.

More studies in [patients](#) are needed to replicate the findings, Van Stavern said, but he noted that if changes detected with this eye test can be used as markers for Alzheimer's risk, it may be possible one day to screen people as young as their 40s or 50s to see whether they are at risk for the disease.

"We know the pathology of Alzheimer's disease starts to develop years before symptoms appear, but if we could use this [eye test](#) to notice when the

pathology is beginning, it may be possible one day to start treatments sooner to delay further damage," he said.

More information: O'Bryhim BE, Apte RS, Kung N, Coble D, Van Stavern GP. Optical coherence tomography angiography findings in pre-clinical Alzheimer's disease. *JAMA Ophthalmology*, Aug. 23, 2018. [DOI: 10.1001/jamaophthalmol.2018.3556](https://doi.org/10.1001/jamaophthalmol.2018.3556)

Provided by Washington University School of Medicine

APA citation: Alzheimer's one day may be predicted during eye exam (2018, August 23) retrieved 20 September 2019 from <https://medicalxpress.com/news/2018-08-alzheimer-day-eye-exam.html>

This document is subject to copyright. Apart from any fair dealing for the purpose of private study or research, no part may be reproduced without the written permission. The content is provided for information purposes only.